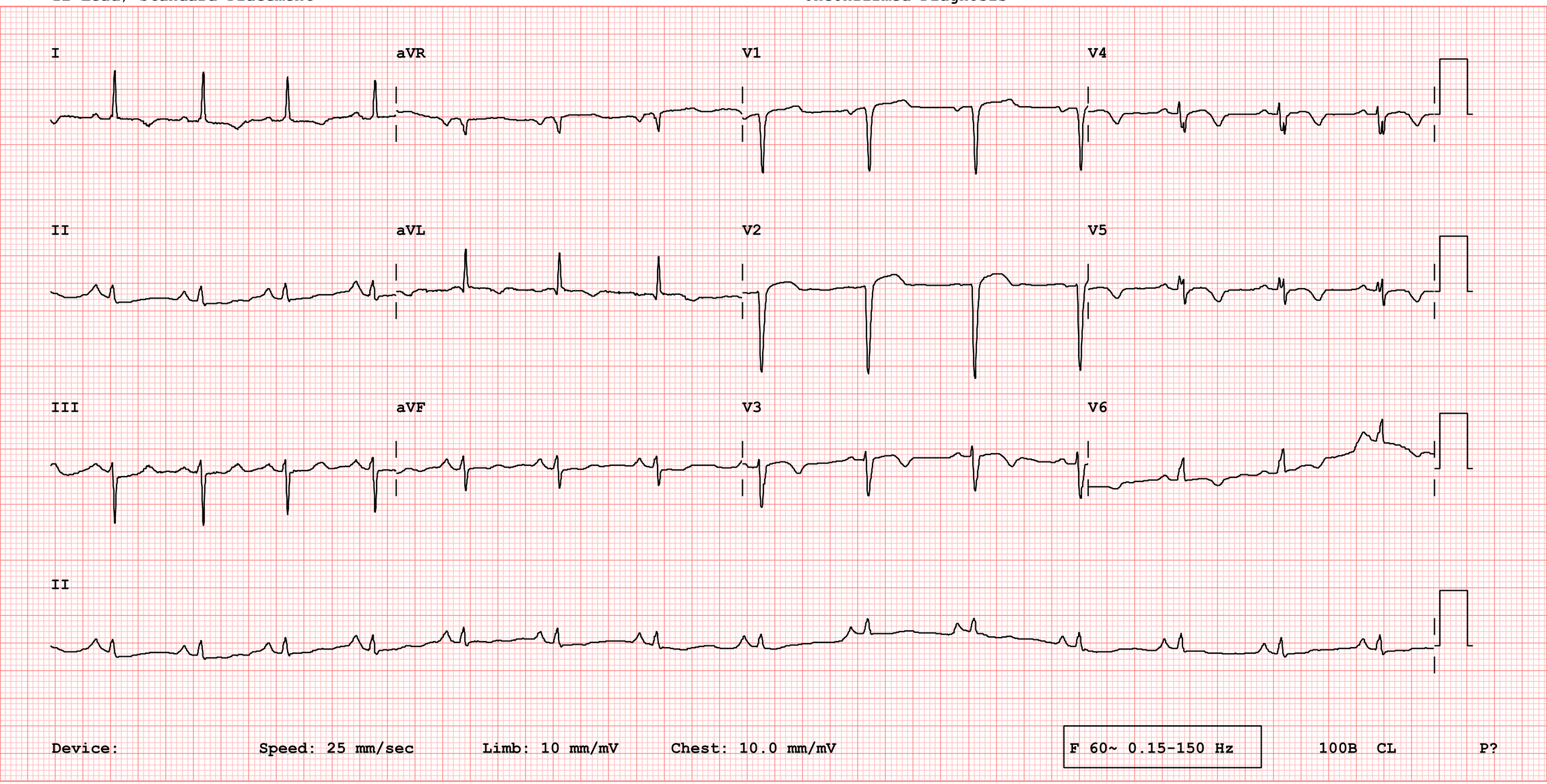
PAMULAPARTHI VENKATA HARIHARARAO 12/07/2022 10:35:56

62 Years Male SRINIVASA HEART CENTRE,HNK,WGL.

Rate	86	. SINUS RHYTHM	normal P axis, V-rate 50- 99
RR	698	. ANTEROSEPTAL INFARCT, OLD	Q >40mS, V1-V2
PR	153	. ABNORMAL T, CONSIDER ISCHEMIA, LATERAL LEADS	T <-0.20mV, I aVL V5 V6
QRSD	113		
QT	352		
QTcB	421		
QTcF	397		
--AXIS--			
P	73		
QRS	-7		
T	157		

- ABNORMAL ECG -

12 Lead; Standard Placement Unconfirmed Diagnosis



Device: Speed: 25 mm/sec Limb: 10 mm/mV Chest: 10.0 mm/mV F 60~ 0.15-150 Hz 100B CL P?